

PennHIP Report

Referring Veterinarian: Dr Emily Meinholz
Clinic Name: Chippewa Veterinary Clinic
Email: chipvet@chippewavet.com
Clinic Address: 14961 81st Ave.

Chippewa Falls, WI 54729

Phone: (715) 723-3655

Fax: (715) 723-5245

Patient Information

Client: Mars, Sandra
Tattoo Num:
Patient Name: Harper
Patient ID: 71106
Reg. Name: MCJARE'S ENCHANTED HEAVENLY
HARPER
Registration Num: PR23511110
PennHIP Num: 177990
Microchip Num: 981020037252930
Species: Canine
Breed: STANDARD POODLE
Date of Birth: 02 Jan 2021
Age: 19 months
Sex: Female
Weight: 39 lbs/17.7 kgs
Date of Study: 22 Aug 2022
Date Submitted: 22 Aug 2022
Date of Report: 25 Aug 2022

Findings

Distraction Index (DI): Right DI = 0.38, Left DI = 0.36.
Osteoarthritis (OA): **No radiographic evidence of OA for either hip.**
Cavitation/Other Findings: No cavitation present.

Interpretation

Distraction Index (DI): The laxity ranking is based on the hip with the greater laxity (larger DI). In this case the DI used is 0.38.

OA Risk Category: The DI is between 0.31 and 0.49. This patient is at mild risk for hip OA.

Distraction Index Chart:



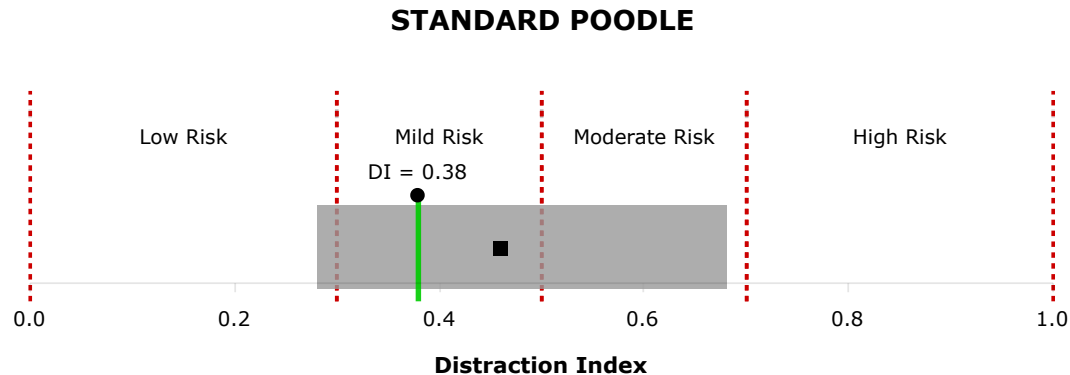

BREED STATISTICS: This interpretation is based on a cross-section of 5784 canine patients of the STANDARD POODLE breed in the AIS PennHIP database. The gray strip represents the central 90% range of DIs (0.28 - 0.68) for the breed. The breed average DI is 0.46 (solid square). The patient DI is the solid circle (0.38).

SUMMARY: The degree of laxity (DI = 0.38) falls within the central 90% range of DIs for the breed. This amount of hip laxity places the hip at a mild risk to develop hip OA. **No radiographic evidence of OA for either hip.**