Websites: http://www.nbmedicine.org http://www.sciencepub.net/nurse

Emails: editor@sciencepub.net nbmeditor@gmail.com

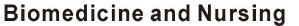



Study of Corneal Endothelial Changes after Intravitreal Injection of Ranibizumab (Lucentis) in Cases of Retinal Vein Occlusion

Radwa Nabil Mohamed Shokeir (MSCh), Mohamed Sameh El Shorbagy (MD), Moataz Mohamed Sabry (MD), Amr Fawzy Sharaf (MD)

> Ophthalmology Department, Faculty of Medicine, Tanta University, Tanta, Egypt rnsh123@gmail.com

Abstract: Introduction: Intravitreal ranibizumab (Lucentis®) is an effective short-term treatment for (retinal neovascularization) and persistent macular edema secondary to retinal vein occlusion (RVO). Intravitreal ranibizumab may cause changes in the corneal endothelium. **Aim:** The aim of this study is to evaluate corneal endothelial changes after intravitreal injection of Ranibizumab (Lucentis) in cases of Retinal Vein Occlusion. **Patients and Methods:** This prospective case series study included 30 patients with RVO to evaluate corneal endothelial changes by Specular microscopy after intravitreal injection of ranibizumab. **Results:** There was an insignificant difference between before and one month after the last intravitreal injection as regard to endothelial cell density, coefficient of variation in cell size and hexagonality of endothelial cells (P = 0.614, 0.677 and 0.687). **Conclusion:** Repeated intravitreal injections of ranibizumab (Lucentis®) don't seem to cause substantial changes in the corneal endothelium by specular microscopy after one month after finishing three times of injection in RVO patients.

[Radwa Nabil Mohamed Shokeir, Mohamed Sameh El Shorbagy, Moataz Mohamed Sabry, Amr Fawzy Sharaf Study of Corneal Endothelial Changes after Intravitreal Injection of Ranibizumab (Lucentis) in Cases of Retinal Vein Occlusion. *Biomedicine and Nursing* 2020;6(4): 22-25]. ISSN 2379-8211 (print); ISSN 2379-8203 (online). http://www.nbmedicine.org. 3. doi:10.7537/marsbnj060420.03.

Keywords: Corneal Endothelial, Ranibizumab (Lucentis), Retinal Vein

1. Introduction:

Retinal vein occlusion (RVO) is a common vascular disorder of the retina and one of the most common causes of vision loss worldwide. Specifically, it is the second most common cause of blindness from retinal vascular disease after diabetic retinopathy. There are central retinal vein occlusion (CRVO) and branch retinal vein occlusion (BRVO)^(1,2).

Retinal venous occlusion is classified into non ischemic type which represents 75% of cases at which the cause of diminution of vision is due to macular edema and ischemic type which represents the rest of the ratio at which cause of diminution of vision is due to macular ischemia. Fluorescein angiography (FA) provides information mainly about retinal vascular system, also permits localization and qualitative evaluation of abnormal vascular permeability ⁽³⁾.

Loss of vision may result from persistent macular changes as: macular edema, macular ischemia or neovascular glaucoma⁽⁴⁾.

In eyes with macular edema resulting from RVO, the increased retinal thickness could be measured by Optical coherence tomography (OCT) which also demonstrate the microstructural abnormalities of the macular area with Cystoid macular edema (CME). Vascular endothelial growth factors (VEGF) is a stimulus for persistent capillary leakage, neovascularization and macular edema that result from retinal vein occlusion ⁽⁵⁾.

Ranibizumab (trade name Lucentis) is a monoclonal antibody fragment (Fab). It is an antiangiogenic (antiVEGF). Intravitreal ranibizumab (Lucentis) is an effective short-term treatment for (retinal neovascularization) and persistent macular edema secondary to retinal vein occlusion. Intravitreal ranibizumab may cause changes in the corneal endothelium ⁽⁶⁾.

The corneal endothelium is a monolayer of 350,000 to 500,000 specialized cells that cover the posterior surface of the cornea. The primary physiological function of the corneal endothelium is to maintain the health and transparency of the corneal stroma. The endothelium must serve two functions to maintain the health and clarity of the stroma. It must control hydration (maintain stromal deturgescence) and it must be permeable to nutrients and other molecules from the aqueous humor. The endothelium maintains stromal deturgescence by functioning both as a barrier to fluid movement into the cornea and an active pump that moves ions and draws water

osmotically from the stroma to the aqueous humor. The combined leaky barrier and fluid pump has sometimes been called a pump-leak mechanism ⁽⁷⁾.

Specular microscopy is a non-invasive photographic technique that allows you to visualize and analyze the corneal endothelium and is used to determine the number of cells per square millimeter of corneal endothelium that facilitates rapid and accurate diagnosis of corneal endotheliopathies which affect the structure and function of the corneal endothelium and it is used to detect endothelial damage or disease that was not seen by slit lamp examination ⁽⁸⁾.

2. Patients and Methods:

This prospective case series study included 30 patients with retinal vein occlusion who are selected from Tanta University Ophthalmology outpatient clinic to evaluate corneal endothelial changes by Specular microscopy after intravitreal injection of Ranibizumab (Lucentis).

Inclusion criteria:

Patients with retinal vein occlusion either ischemic or non-ischemic who were treated with intravitreal injection of Ranibizumab (Lucentis).

Exclusion Criteria:

1. Patients with contraindication to Ranibizumab (Lucentis) injection e.g. history of myocardial infarction, cerebrovascular stroke or ocular infection.

2. Patients with other corneal diseases that affect the visualization of corneal endothelium e.g. corneal dystrophy, corneal opacity and previous corneal surgery.

3. Patient with chronic systemic diseases e.g. Diabetes Mellitus and renal failure.

History taking and examination to all patients as the following:

History:

1. Personal history including age, sex and occupation.

2. History of the present illness: progressive diminution of vision.

3. History of systemic illness e.g. Diabetes Mellitus, Hypertension.

4. Past history of previous ocular surgery, trauma.

5. Family history of similar condition. **Examination:**

Full ophthalmic examination including visual acuity, slit lamp examination, IOP and fundus examination.

Investigation:

• Fluorescein fundus angiography (FFA).

• Optical coherence tomography (OCT) to evaluate macular edema.

• Specular microscopy (TOPCON SP-1P).

Technique of injection:

1. The injection procedure should be carried out in the operating theatre.

2. Topical anesthesia.

3. Topical antiseptic preinjection.

4. Sterile draping.

5. The injection needle should be inserted 3.5-4mm posterior to the limbus into the vitreous cavity.

6. The injection volume is 0.05ml.

7. The injection was done 3 times (one month between each time) $^{(9)}$.

Benefits to the participants:

The participants in this study gained benefits from close follow up that may help in accurate treatment modification according to the case. This also helps in early detection and proper management of any subsequent late complication.

Privacy and confidentiality:

Data were collected in a confidential manner and privacy of all patients was maintained, all the participants' names were hidden and replaced by code numbers to maintain privacy.

Duration of research:

The duration of the research was from November 2018 to November 2019.

Statistical analysis

Statistical analysis was performed by SPSS v25 (SPSS Inc., Chicago, IL, USA). Quantitative variables were presented as mean and standard deviation (SD) and were compared by Student's T- test. Qualitative variables were presented as frequency and percentage (%) and were compared by Chi-square test (X^2). P value < 0.05 was considered significant.

3. Results:

Table 1 show that there were 16 patients (53.3%) with right RVO and 14 patients (46.7%) with left RVO.

		Patients (n = 30)
Side of RVO	Right	16 (53.3%)
Side of KVO	Left	14 (46.7%)

Table 1: Side	of RVO in	the studied	patients
---------------	-----------	-------------	----------

Table 2 shows an insignificant difference between before and one month after the last intravitreal injection as regard to SP:ECD (P = 0.614).

Table 2: Corneal endothelium measurements (SP: ECD) of the studied patients before and one month after the last intravitreal injection

		Pre	Post	P value
SP:ECD	Mean ± SD	2716.07 ± 261.56	2681.93 ± 259.15	0.614
(cells/mm ²)	Range	2187-3208	2157-3189	0.014

Table 3 shows an insignificant difference between before and one month after the last intravitreal injection as regard to SP:HEX (P = 0.677).

Table 3: Corneal endothelium measurements (SP: HEX) of the studied patients before and one month after the last intravitreal injection

		Pre	Post	P value
SP: HEX (%)	Mean ± SD	50.7 ± 4.76	50.57 4.89	0.677
	Range	42-64	42-64	0.077

Table 4 shows an insignificant difference between before and one month after the last intravitreal injection as regard to SP:CV (P = 0.687).

 Table 4: Corneal endothelium measurements (SP: CV) of the studied patients before and one month after the last intravitreal injection

		Pre	Post	P value
SP: CV (%)	Mean ± SD	39.03 ± 3.32	38.87 ± 2.73	0.687
	Range	31-43	32-43	

4. Discussion:

To our knowledge, our study is the first one to evaluate corneal endothelial changes by specular microscopy after intravitreal injection of Ranibizumab (Lucentis) in RVO cases only. Other studies were in other diseases (e.g. macular edema and age-related macular degeneration) or in small number of RVO cases.

Perez-Rico et al. (10) evaluated the effect of monthly intravitreal injections of (0.05 mL, 0.5 mg) ranibizumab for 3 consecutive months on the corneal patients endothelium in with choroidal neovascularization age-related macular in degeneration. There were no significant difference in SP: endothelial cell density (ECD) before injection and at 7 days and 6 months after the first intravitreal ranibizumab injection.

Guzel et al ⁽¹¹⁾ investigated intravitreal injection of 1.25mg/0.05ml ranibizumab for three consecutive months on corneal endothelium of patients with diabetic macular edema. There was no significant difference in SP: endothelial cell density (ECD) before injection or 1 month after the first and third injections.

Coskun ⁽¹²⁾ evaluated the intravitreal injections of ranibizumab administered due to diabetic retinopathy and macular edema to the corneal endothelium. No significant difference was seen in SP: endothelial cell density (ECD) measurements.

Ryu et al ⁽¹³⁾ evaluated the effect of intravitreal injection on the corneal endothelium of ranibizumab in various diseases (16 patients with age-related macular

degeneration; one patient with diabetic macular edema; 2 patients with RVO with ME and one patient with uveitis). The mean SP: endothelial cell density (ECD) wasn't significantly different before and 1 month after injection in any of the 4 groups.

Joshi et al ⁽¹⁴⁾ evaluated the effect of intravitreal 0.5 mg/0.05 ml of ranibizumab on corneal endothelial cell count in phakic and pseudophakic eyes. There was no significant change in SP: endothelial cell density (ECD) before and after intravitreal injection over one month of follow-up.

In our study, there was an insignificant difference between before and one month after the last intravitreal injection as regard to SP: endothelial cell density (ECD) (P = 0.614). Perez-Rico et al. ⁽¹⁰⁾ found no significant

Perez-Rico et al. ⁽¹⁰⁾ found no significant differences in the SP: hexagonality (HEX) before injection and at 7 days and 6 months after the first intravitreal ranibizumab injection.

Guzel et al ⁽¹¹⁾ found no significant difference in SP: hexagonality before injection or 1 month after the first and third injections.

Coskun ⁽¹²⁾ evaluated the intravitreal injections of ranibizumab administered due to diabetic retinopathy and macular edema to the corneal endothelium. No significant difference was seen in SP: hexagonality (HEX) measurements.

In our study, there was an insignificant difference between before and one month after the last intravitreal injection as regard to SP: hexagonality (HEX) (P = 0.677). Perez-Rico et al. ⁽¹⁰⁾ found no significant differences in SP: coefficient of variation of cell area (CV) before injection and at 7 days and 6 months after the first intravitreal ranibizumab injection.

Guzel et al ⁽¹¹⁾ found no significant difference in SP: coefficient of variation of cell area (CV) before injection or 1 month after the first and third injections.

Coskun ⁽¹²⁾ evaluated the intravitreal injections of ranibizumab administered due to diabetic retinopathy and macular edema to the corneal endothelium. No significant difference was seen in SP: coefficient of variation of cell area (CV) measurements.

In our study, there was an insignificant difference between before and one month after the last intravitreal injection as regard to SP: coefficient of variation of cell area (CV) (P = 0.687).

Recommendations:

• Further studies with larger sample size, in multi-center and different countries are needed to generalize our results.

• Also, studies for a larger duration of followup 6 to 12 months should be performed.

References:

- 1. Madhusudhana KC, Newsom RS. Central retinal vein occlusion: the therapeutic options. Can J Ophthalmol. 2007; 42(2):193-5.
- Hayreh SS, Zimmerman MB, Podhajsky P. Incidence of various types of retinal vein occlusion and their recurrence and demographic characteristics. Am J Ophthalmol. 1994; 117(4):429-41.
- Takahashi K, Muraoka K, Kishi S, Shimizu K. Formation of retinochoroidal collaterals in central retinal vein occlusion. Am J Ophthalmol. 1998; 126(1):91-9.
- Noma H, Funatsu H, Yamasaki M, Tsukamoto H, Mimura T, Sone T, et al. Pathogenesis of macular edema with branch retinal vein occlusion and intraocular levels of vascular endothelial growth factor and interleukin-6. Am J Ophthalmol. 2005; 140(2):256-61.

- Catier A, Tadayoni R, Paques M, Erginay A, Haouchine B, Gaudric A, et al. Characterization of macular edema from various etiologies by optical coherence tomography. Am J Ophthalmol. 2005; 140(2):200-6.
- 6. Krohne TU, Liu Z, Holz FG, Meyer CH. Intraocular pharmacokinetics of ranibizumab following a single intravitreal injection in humans. Am J Ophthalmol. 2012;154(4):682-6.e2.
- 7. Maurice D. The cornea and sclera In: Davson H, editor. The Eye, 3rd edn Academic Press: Orlando; 1984. p. 85-102.
- 8. Bourne WM, Kaufman HE. Specular microscopy of human corneal endothelium in vivo. Am J Ophthalmol. 1976; 81(3):319-23.
- 9. Schimel AM, Scott IU, Flynn HW. Endophthalmitis after intravitreal injections: should the use of face masks be the standard of care? Arch Ophthalmol. 2011; 129(12):1607-9.
- Perez-Rico C, Benitez-Herreros J, Castro-Rebollo M, Gomez-Sangil Y, Germain F, Montes-Mollon MA, et al. Effect of intravitreal ranibizumab on corneal endothelium in agerelated macular degeneration. Cornea. 2010; 29(8):849-52.
- Guzel H, Bakbak B, Koylu MT, Gonul S, Ozturk B, Gedik S. The effect and safety of intravitreal injection of ranibizumab and bevacizumab on the corneal endothelium in the treatment of diabetic macular edema. Cutan Ocul Toxicol. 2017; 36(1):5-8.
- Coskun M. Effects of Intravitreal Injection of Ranibizumab and Aflibercept on Corneal Endothelium and Central Corneal Thickness. Beyoglu Eye J 2018; 3(2):86-90.
- Ryu SJ, Shin YU, Kang MH, Seong M, Cho HY. The Effect of Intravitreal Injection on the Corneal Endothelium. J Korean Ophthalmol Soc. 2017; 58(4):401-7.
- Joshi M, Naik MP, Sarkar L. Effect of intravitreal anti-vascular endothelial growth factor on corneal endothelial cell count and central corneal thickness in Indian population. J Family Med Prim Care. 2019; 8(7):2429-32.

2/6/2021