

PennHIP Report

Referring Veterinarian: Dr Emily Meinholz
Clinic Name: Chippewa Veterinary Clinic
Email: chipvet@chippewavet.com
Clinic Address: 14961 81st Ave.

Chippewa Falls, WI 54729

Phone: (715) 723-3655

Fax: (715) 723-5245

Patient Information

Client: Mars, Sandra
Tattoo Num:
Patient Name: Hippie
Patient ID: 70448
Reg. Name: PEACE LOVE AND HIPPIE DUST
Registration Num:
PennHIP Num: 173294
Microchip Num: 956000013741428
Species: Canine
Breed: STANDARD POODLE
Date of Birth: 20 Oct 2018
Age: 43 months
Sex: Female
Weight: 43 lbs/19.5 kgs
Date of Study: 10 May 2022
Date Submitted: 10 May 2022
Date of Report: 12 May 2022

Findings

Distraction Index (DI): Right DI = 0.43, Left DI = 0.41.
Osteoarthritis (OA): Radiographic evidence of MILD OA on the right hip, evidence of MILD OA on the left hip.
Cavitation/Other Findings: No cavitation present.

Interpretation

Distraction Index (DI): The laxity ranking is based on the hip with the greater laxity (larger DI). In this case the DI used is 0.43.

OA Risk Category: The DI is between 0.31 and 0.49. This patient is at mild risk for hip OA.

Distraction Index Chart:



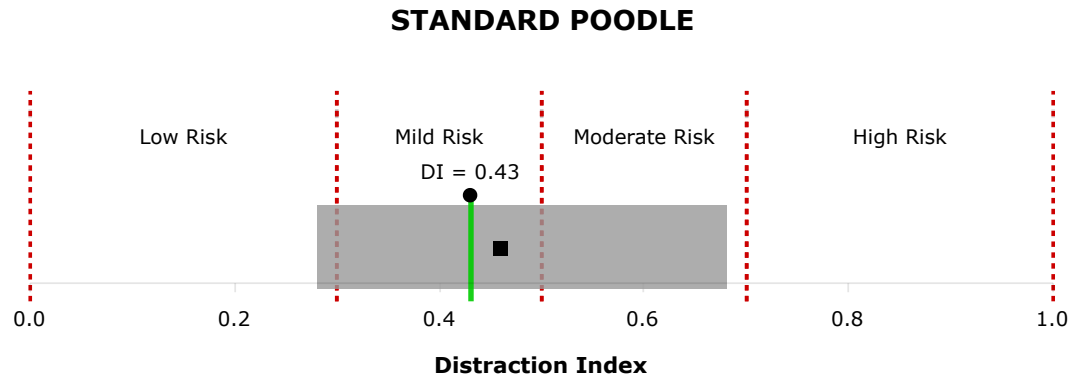

BREED STATISTICS: This interpretation is based on a cross-section of 5574 canine patients of the STANDARD POODLE breed in the AIS PennHIP database. The gray strip represents the central 90% range of DIs (0.28 - 0.68) for the breed. The breed average DI is 0.46 (solid square). The patient DI is the solid circle (0.43).

SUMMARY: The degree of laxity (DI = 0.43) falls within the central 90% range of DIs for the breed. This amount of hip laxity places the hip at a mild risk to develop hip OA. Radiographic evidence for OA was found on one or both hips (see findings) confirming the diagnosis of Hip Dysplasia. Radiographic evidence of MILD OA on the right hip, evidence of MILD OA on the left hip.