Case Report

International Journal of Dental and Health Sciences
Volume 02, Issue 01

PLEXIFORM AMELOBLASTOMA OF ANTERIOR MANDIBLE: A CASE REPORT

Himanshu Shrivastava[1],Naveen Kumar[2],Nazrealam Ansari[3],Neha Khurana[4],Jay Gopal Ray[5]

1.Dept.Oral & Maxillofacial Pathology, K.M Shah Dental College & Hospital, Vadodara
2.Dept.Oral & Maxillofacial Pathology, Dr.R.Ahmad Dental College & Hospital, Kolkata
3.Dept.Oral & Maxillofacial Pathology, Dr.R.Ahmad Dental College & Hospital, Kolkata
4.Dept.Oral & Maxillofacial Pathology, K.M Shah Dental College & Hospital, Vadodara
5.Dept.Oral & Maxillofacial Pathology, Dr.R.Ahmad Dental College & Hospital, Kolkata

ABSTRACT:

Ameloblastoma is a benign tumor of odontogenic epithelium which is more commonly seen in the posterior region of mandible and the maxilla. About 66% of ameloblastomas occur in mandible most often in the molar ascending ramus area, while only 10% is seen in mandibular anterior area. Ameloblastomas are slow growing, locally invasive, rarely malignant and in most cases can cause severe abnormalities of the face and jaw. These are seen usually between 40 and 60 years of age. Radiographically it appears as radiolucent lesion usually with well circumscribed borders. Early lesions usually appear unilocular while established ones are generally multilocular. In the present study A 22-year-old Indian male presented with a swelling in anterior region of lower jaw for 5 months, a case of unusually large plexiform ameloblastoma was presented with its clinical, radiological, histological features and and this is the addition of one more case in the literature.

Key words: Ameloblastoma, mandible, odontogenic tumors.

INTRODUCTION:

Ameloblastoma is an epithelial odontogenic neoplasm mostly of enamel organ-type tissue that has not undergone differentiation to the point of hard tissue formation [1]. It represents 10% of all the tumors of the jaw bone [2]. Ameloblastomas are benign but locally invasive neoplasm and a low propensity to metastasize[3]. These arise in the molar-ramus area of the mandible, and are occasionally associated with unerupted third molar teeth [4].

Ameloblastoma appears most commonly in the third to fifth decades but the lesion can be found in any age group including children[5].They are usually asymptomatic, usually recognized on routine radiographic examination but may be associated with jaw expansion ,root displacement, root resorption and facial disfigurement[4]. Ameloblastomas are reported to be more common in dark skinned people and in developing nations [6].

The chief histopathological variants of ameloblastoma are the follicular and plexiform types, followed by the acanthomatous and granular cell types and desmoplastic, basal cell, clear cell ameloblastoma, keratoameloblastoma and papilliferous ameloblastoma are uncommon variants [4]. Radiologically they

*Corresponding Author Address: Dr Himanshu Shrivastava,Dept.Oral & Maxillofacial Pathology, K.M Shah Dental College & Hospital, Vadodara. Email: himanshu.srivastava97@gmail.com

are unilocular or multilocular radiolucency with a honeycomb or soap bubble appearance.

CASE DETAIL:

A 22-year-old Indian male presented with a swelling in anterior region of lower jaw for 5 months. Clinical examination revealed a diffuse swelling in the anterior mandible, measuring 6 cm x 4 cm in size, with obliteration of the labial and lingual vestibule (figure1) .The swelling was non-tender. Mucosa over the swelling appeared ulcerated. There were no palpable lymph nodes in the cervical region. A review of other systems did not reveal any significant findings and haematological findings were within normal limits.

A panoramic radiograph revealed a multilocular radiolucency extending from 37 to 47 (Figure 2). Root resorption was seen in relation to 33, 34, 35, 36 and 47. The base of the mandible was damaged and thinned.

An incisional biopsy was done and the specimen was sent for histopathological examination. Histopathology revealed odontogenic epithelium arranged as a tangled network of anastomosing strands with peripheral tall columnar cells exhibiting reversal of polarity resembling ameloblasts. The central cells were loosely arranged resembling stellate reticulum with areas of extensive cystic degeneration. The supporting connective tissue stroma showed moderate vascularity, moderate chronic inflammatory cell infiltrate. The histopathological diagnosis was plexiform ameloblastoma (Figure 3). Under general anaesthesia a segmental resection of anterior mandible was performed. The histopathology of the excisional biopsy specimen was consistent with the findings of the incisional biopsy report. Two years later the patient underwent microvascular reconstruction of the mandible.

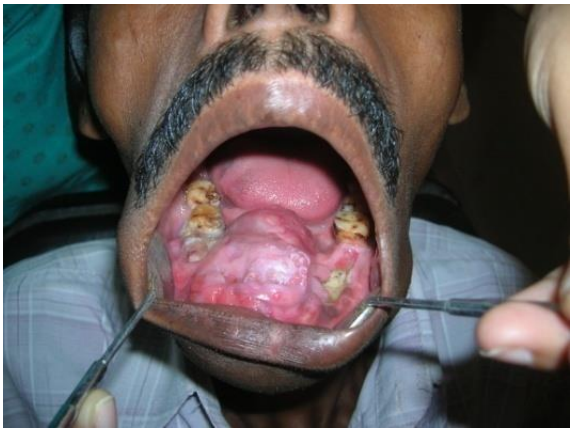

Figure1: Intraoral view shows obliteration of labial and lingual vestibule

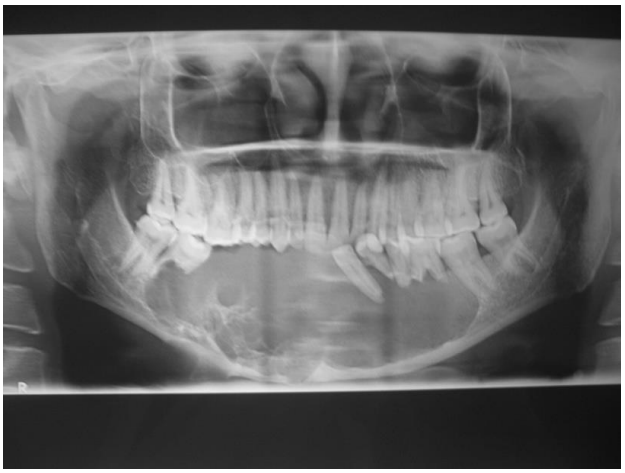

Figure 2:Radiograph showing multilocular radiolucency extending from 37 to 47 and root resorption in relation to 36,35,34,33 and 47.

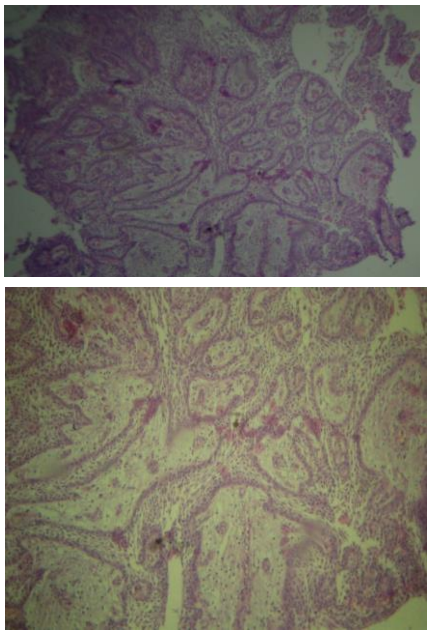

Figure 3: Photomicrograph demonstrates a plexiform ameloblastoma predominantly composed of the epithelium arranged as a tangled network of anastomosing strands

DISCUSSION:

Generally, odontogenic tumours have been reported to be rare and accounts for only 1 % of the jaw tumors [4]. Numerous histological patterns have been described in ameloblastomas and most common being follicular and plexiform types. The most common location of ameloblastomas is posterior regions of jaw, but this case is a rare case of plexiform ameloblastoma involving anterior mandible.

Ameloblastoma is a benign locally invasive neoplasm with high rate of recurrence. Shafer et al. postulated that ameloblastomas arise from either cell rests of the enamel organ,epithelium of odontogenic cysts, disturbances of the developing enamel organ,basal cells of the surface epithelium or heterotropic epithelium in other parts of the body [7] .

Ameloblastoma can appear at any age but 3rd to 5th decade is most commom and does not show any predilection towards any gender, but in our case the patient is 22 years of age. The most favored site is the ascending ramus (70%) followed by the premolar region (20%), anterior region (10%) and 10-15% are associated with a non-erupted tooth [4].Clinically, it usually manifests as a painless swelling, and can be accompanied by facial deformity, malocclusion, ulceration, periodontal disease and paresthesia of the affected area [8].

Kim et al. stated that ameloblastoma is characterized by the proliferation of epithelial cells arranged on a stroma of conjunctive vascular tissue in locally invading structures that resemble the enamel organ at different stages of differentiation. Diverse histological patterns have been described in the literature and include follicular, plexiform, acanthomatous, papilliferous-keratotic, desmoplastic, granular, vascular and those with dentinoid induction. The tumor found in our patient was an ameloblastoma of the plexiform type. The term plexiform refers to the appearance of anastomosing islands of odontogenic epithelium in contrast to a follicular pattern [9].

Histopathological features in our case showed anastomosing sheets and cords of

odontogenic epithelium. The epithelium displayed tangled network of anastomosing strands, a stellate, reticulum-type appearance, arranged as enclosing cysts of various sizes.

CONCLUSION:

Ameloblastomas are enigmatic group of oral neoplasms that can occur not only in posterior region but also in anterior region of jaw. Thorough knowledge of the ameloblastic neoplasms is significant to clinician for effective treatment strategies and to prevent recurrences.

REFERENCES:

1. Woo S, Smith-Williams JE, Sciubba JJ, Lippers S. Peripheral Ameloblastoma of the Buccal Mucosa: Case Report and Review of the English literature. Oral surg, Oral Med Oral pathol. 1987;67:78–84. doi: 10.1016/0030-4220(87)90344-6.
2. Becelli R, Carboni A, Cerulli G, Perugini M, Iannetti G. Mandibular ameloblastoma: Analysis of surgical treatment carried out in 60 patients between 1977 and 1998. J Craniofac Surg. 2002;13:395–400.
3. Gardner DG, Heikinheimo K, Shear M, Philipsen HP, Coleman H: Ameloblastomas. In: Barnes L, Eveson JW, Reichart P, Sidransky (eds), World Health Organization classification of tumours. Pathology and genetics of head and neck tumours. Lyon: IARC Press, 296e300, 2005
4. Nakamura N, Mitsuyasu T, Higuchi Y, Sandra F, Ohishi M. Growth characteristics of ameloblastoma involving the inferior alveolar nerve: A clinical and histopathologic study. Oral Surg Oral Med Oral Pathol Oral Radiol Endod. 2001;91:557–62.
5. Adebiyi KE, Ugboko VI, Omoniyi-Esan GO, Ndukwe KC, Oginni FO. Clinicopathological analysis of histological variants of ameloblastoma in a suburban Nigerian population. Head Face Med. 2006; 2:42.
6. Reichart PA, Philipsen HP, Sonner S: Ameloblastoma: biological profile of 3677 cases. Eur J Cancer B Oral Oncol 31B: 86e99, 1995.
7. Shafer WG, Hine MK, Levy BM, Tomich CE. Ectodermal Tumours of odontogenic origin. Philadelphia J.B. Saunders; 1983. pp. 276–292.
8. Dahlkemper P, Wolcott JF, Pringle GA, Lamar Hicks M. Periapical central giant cell granuloma: A potential endodontic misdiagnosis. Oral Surg Oral Med Oral Pathol Oral Radiol Endod. 2000;90:739–45.
9. Kim SG, Jang HS. Ameloblastoma: A clinical, radiographic and histopathologic analysis of 71 cases. Oral Surg Oral Med Oral Pathol Oral Radiol Endod. 2001;91:649–53.