

Owner's Copy

## PennHIP Report

Referring Veterinarian: Dr Joel Mayberry Clinic Name: Chippewa Veterinary Clinic

Email: chipvet@chippewavet.com Clinic Address: 14961 81st Ave.

Chippewa Falls, WI 54729

Phone: (715) 723-3655

Fax: (715) 723-5245

#### Patient Information

Client: Endvick, McKenna

Tattoo Num:

Patient Name: Kirin Patient ID: 70396

Reg. Name: MCJARE'S MAJESTIC LEGENDARY

**KIRIN** 

Registration Num: PR25209205

PennHIP Num: 179323

Microchip Num: 956000013741049

Species: Canine

Breed: STANDARD POODLE Date of Birth: 16 Feb 2022

Age: 7 months

Sex: Male

Weight: 49.5 lbs/22.5 kgs Date of Study: 23 Sep 2022 Date Submitted: 24 Sep 2022 Date of Report: 25 Sep 2022

### **Findings**

Distraction Index (DI): Right DI = 0.35, Left DI = 0.38.

Osteoarthritis (OA): No radiographic evidence of OA for either hip.

Cavitation/Other Findings: No cavitation present.

# Interpretation

Distraction Index (DI): The laxity ranking is based on the hip with the greater laxity (larger DI). In this case the DI used is 0.38.

OA Risk Category: The DI is between 0.31 and 0.49. This patient is at mild risk for hip OA. Distraction Index Chart:

#### **STANDARD POODLE**

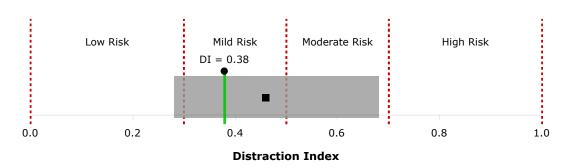

**BREED STATISTICS:** This interpretation is based on a cross-section of 5784 canine patients of the STANDARD POODLE breed in the AIS PennHIP database. The gray strip represents the central 90% range of DIs (0.28 - 0.68) for the breed. The breed average DI is 0.46 (solid square). The patient DI is the solid circle (0.38).

**SUMMARY:** The degree of laxity (DI = 0.38) falls within the central 90% range of DIs for the breed. This amount of hip laxity places the hip at a mild risk to develop hip OA. **No radiographic evidence of OA for either hip.**