Management of Women with Low-grade Squamous Intraepithelial Lesions (LSIL)*†



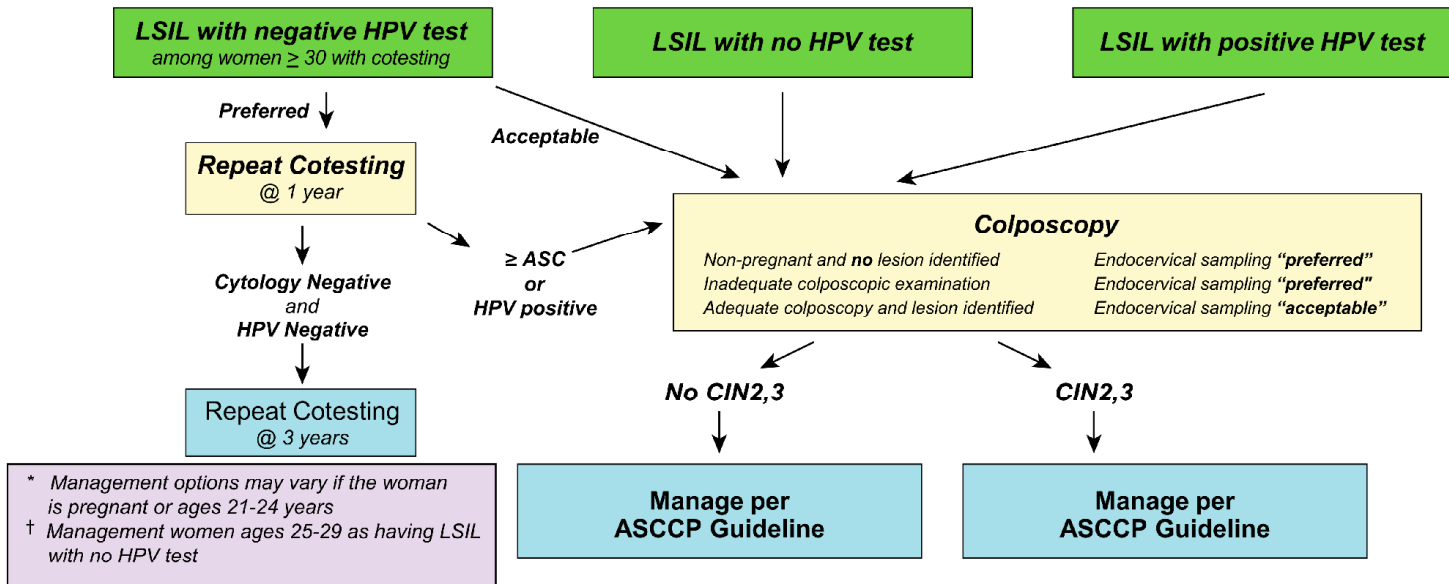

* Management options may vary if the woman is pregnant or ages 21-24 years

† Management women ages 25-29 as having LSIL with no HPV test

© Copyright, 2013. American Society for Colposcopy and Cervical Pathology. All rights reserved.

