

**Patient Information**

Client: Mars, Sandra

Tattoo Num:

Patient Name: MCJARE'S MAJESTIC  
AUTUMN ASPEN

Patient ID: 68852

Reg. Name:

Registration Num: PR21652305

PennHIP Num: 164001

Microchip Num:

Species: Canine

Breed: STANDARD POODLE

Date of Birth: 10 Jan 2021

Age: 9 months

Sex: Male

Weight: 51 lbs/23.1 kgs

Date of Study: 26 Oct 2021

Date Submitted: 26 Oct 2021

Date of Report: 29 Oct 2021

**Findings**

Distraction Index (DI): Right DI = 0.30, Left DI = 0.40.

Osteoarthritis (OA): **No radiographic evidence of OA for either hip.**

Cavitation/Other Findings: No cavitation present.

**Interpretation**

Distraction Index (DI): The laxity ranking is based on the hip with the greater laxity (larger DI). In this case the DI used is 0.40.

OA Risk Category: The DI is between 0.31 and 0.49. This patient is at mild risk for hip OA.

Distraction Index Chart:



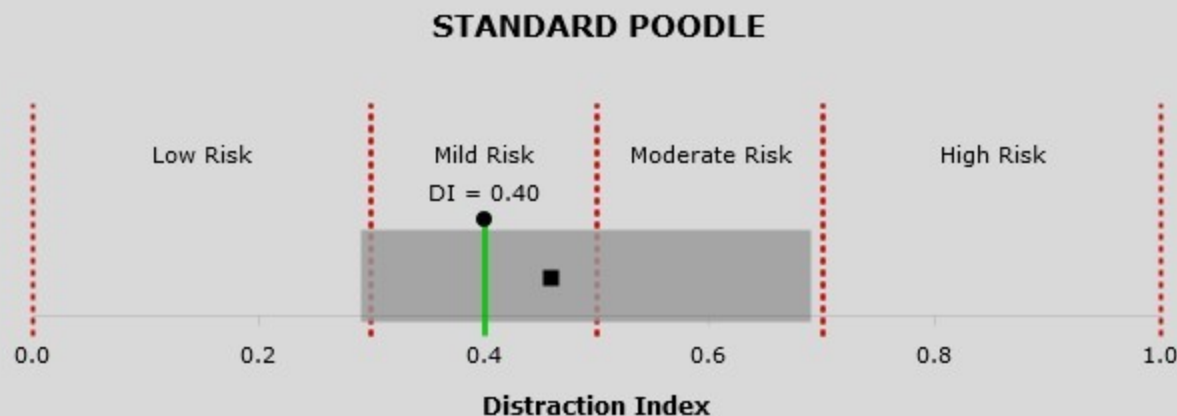

**BREED STATISTICS:** This interpretation is based on a cross-section of 4881 canine patients of the STANDARD POODLE breed in the AIS PennHIP database. The gray strip represents the central 90% range of DIs (0.29 - 0.69) for the breed. The breed average DI is 0.46 (solid square). The patient DI is the solid circle (0.40).