Management of Pregnant Women with Low-grade Squamous Intraepithelial Lesion (LSIL)



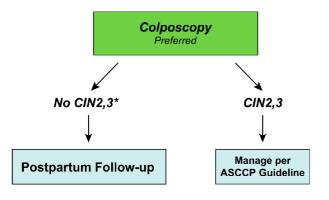

Defer Colposcopy

(Until at least 6 weeks postpartum) Acceptable

* In women with no cytological, histological, or colposcopically suspected CIN2,3 or cancer

