

Darius Hines

Multiple Traumatic Injuries

Right Tripod Zygomaticomaxillary Complex Fracture

Jan. 7, 2015 CT Scan
Image 56/102 Axial View

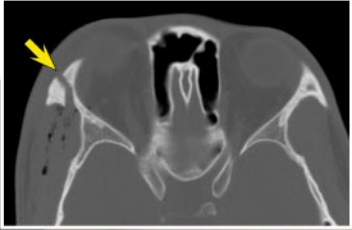

Image
21/83

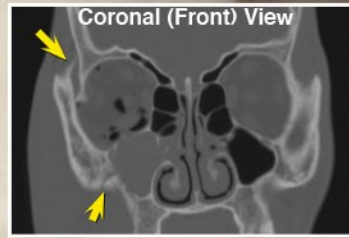

Image
43/104

